

## Black Tongue from Use of Antiacid



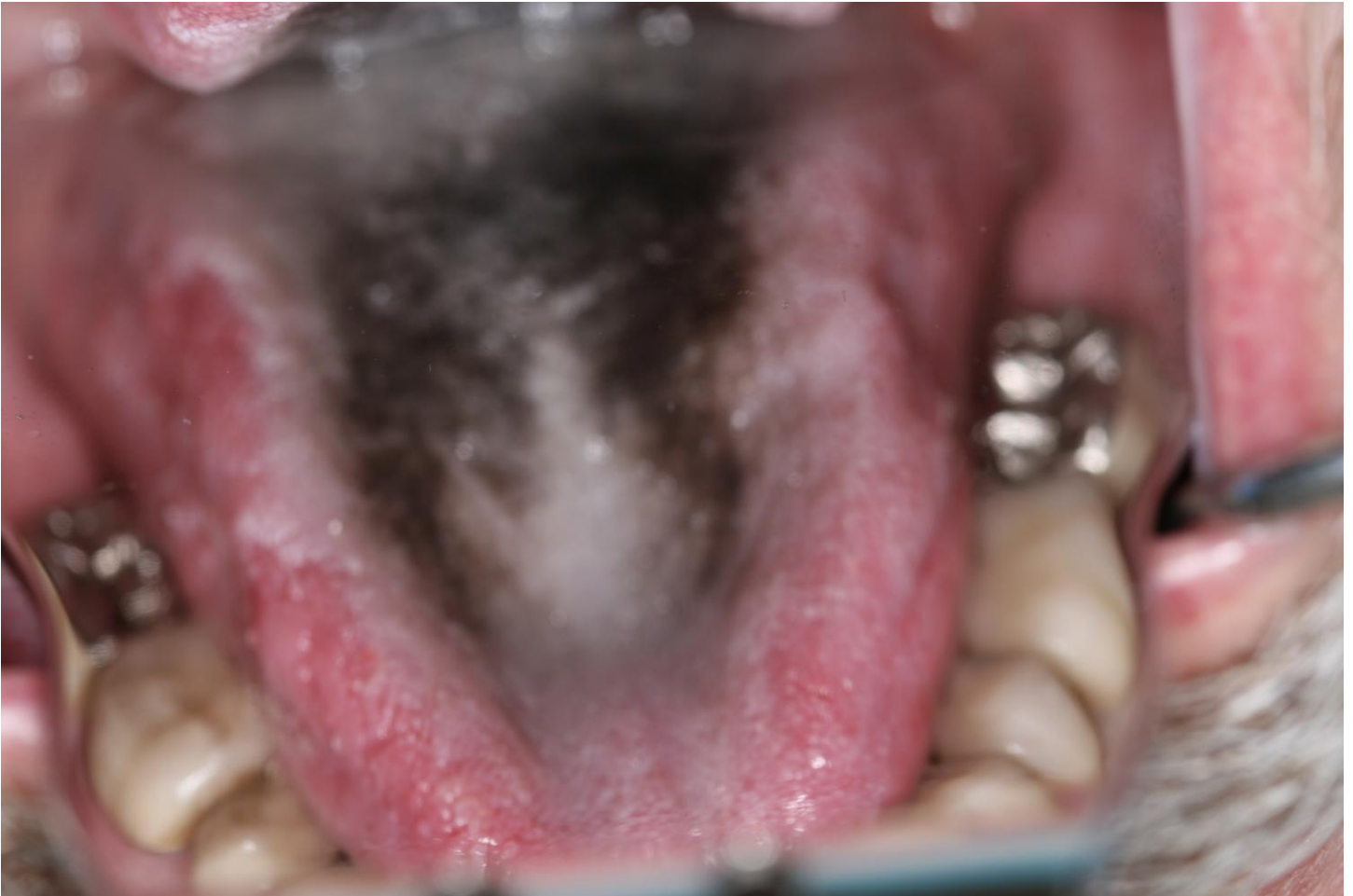

Patient has GERD and frequent heartburn, had used Pepto-bismol which turns the dorsum of the tongue black due to the presence of oral flora, material alba in an acidic environment.