

Amelogenesis Imperfecti



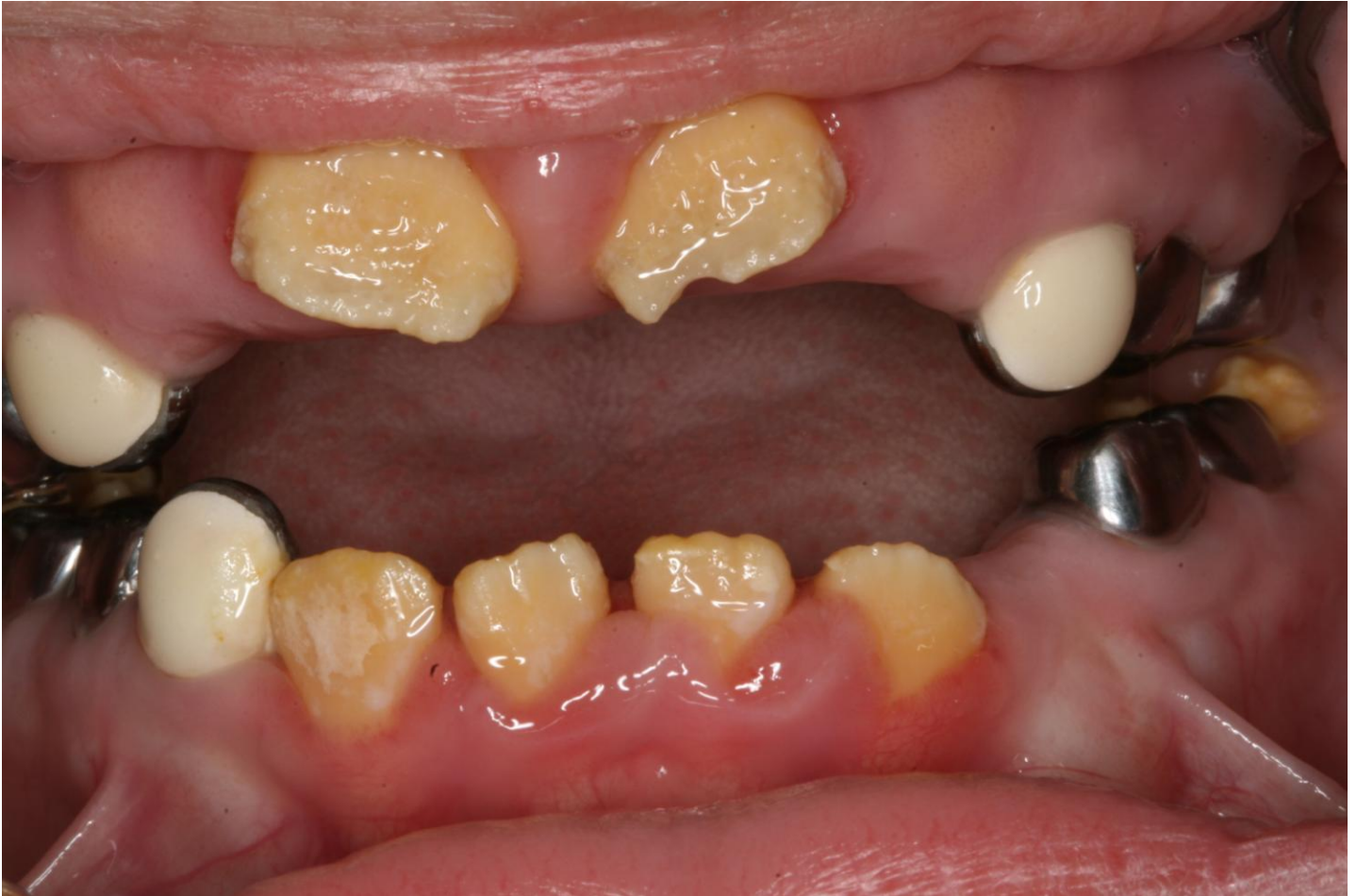

Frontal view of patient with amelogenesis imperfecti, premature exfoliation of primary teeth was prevented by the placement of stainless steel crowns. Permanent teeth severely affected.